

In utero intestinal perforation presenting as Ileal atresia with calcification: A Case Report

RAJENDRA K GHRITLAHAREY, JYOTI SRIVASTAVA

ABSTRACT

We report a case of intrauterine bowel perforation presenting as ileal atresia with calcification. A seven-day-old girl presented with abdominal distension, bilious vomiting and not passing meconium. A provisional diagnosis of distal ileal atresia was made on clinical examination and investigations. Exploratory laparotomy revealed distal ileal atresia type IV, a calcified mass attached

to atretic ileum and adhesions. Adhesiolysis, resection of atretic segments with calcified mass and ileostomy was done. She was on regular follow up for one month, thereafter lost to follow up.

Key Words: Intrauterine intestinal perforation, Ileal atresia, Calcification, Ileostomy

INTRODUCTION

Meconium peritonitis is a sterile chemical peritonitis resulting from perforation of the bowel in utero [1], [2]. In most of the cases the perforation occurs proximal to an obstruction but obstruction may be absent [1], [2].

Causes of the meconium peritonitis include: perforation of jejunoleal atresia, perforation of the Meckel's diverticulum, intussusception, perforation of intestinal duplication, etc. [1], [3], [4].

Postnatally infants may present with abdominal distention, bowel obstruction, cystic collection, peritonitis, etc. The present article reports a case of meconium peritonitis / calcification resulting from in utero perforation of the ileum secondary to ileal atresia.

CASE REPORT

Seven-day-old, 2.25 kg, girl child was referred to us with a history of not passing meconium, abdominal distension and bilious vomiting since birth. She was born full term, delivered normally at hospital to a Gravida III Para II, 25 years old mother. The pregnancy and delivery were

uneventful. The infant was investigated and treated by a pediatrician for 5 days before admission. Clinical examination revealed that she was dehydrated and her general condition was poor. Her abdomen was distended and visible loops of bowel were seen. Abdominal roentgenograms revealed features suggestive of a small-bowel obstruction with intra peritoneal calcification. Ultrasound examination (USG) of the abdomen and pelvis revealed dilated loops of bowel without intra peritoneal collections. A gastrograffin study (upper GI) done previously showed dilated loops of distal ileum and calcification on right side of abdomen and no contrast in colon [Table/Fig 1]. A provisional diagnosis of distal ileal atresia was made. Findings at celiotomy were: dilated ileum and jejunum, distal ileal atresia (type IV), features of antenatal peritonitis and adhesions and a calcified mass 3x2 cm attached to atretic ileum ([Table/Fig 2] and [Table/Fig 3]). Adhesiolysis, resection of the atretic segments, excision of calcified mass and ileostomy was done. Atresia of remaining distal ileum and colon also ruled out and distal ileum was brought out as mucus fistula. The length of ileum proximal to ileocaecal area was about 15 cm. She had an uneventful recovery and discharged on 6th post operative day. Histology of the excised mass showed multiple areas of calcifications and necrosis within the muscular coat as well as on serosal surface [Table/Fig 4]. She was on regular

follow up for one month and was doing well, there after lost to follow up. [Table/Fig 1].



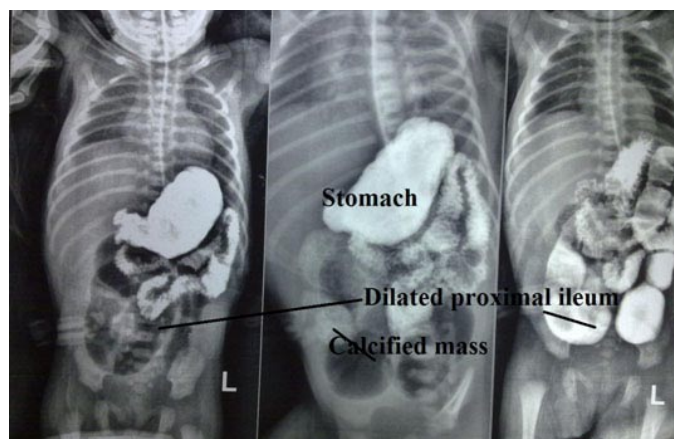

[Table/Fig 1]: Gastrograffin study (upper GI) showing dilated loops of small intestine, calcification on right side of abdomen and no contrast in colon

[Table/Fig 2]



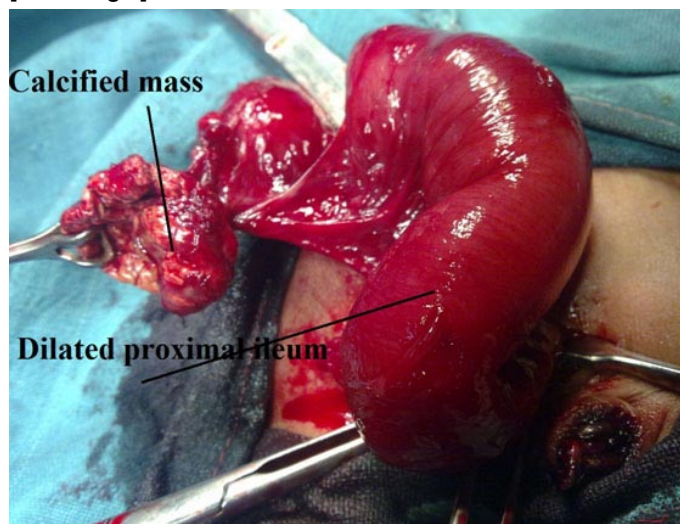

[Table/Fig 2]: Operative photograph showing calcified mass attached to the atretic ileum with dilated proximal ileum

[Table/Fig 3]



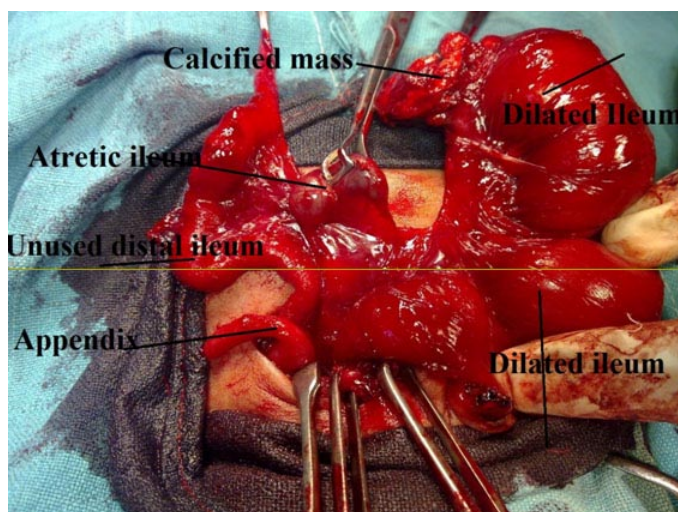

[Table/Fig 3]: Operative photograph showing dilated proximal ileum, calcified mass, ileal atresia (type IV), distal unused ileum and appendix

[Table/Fig 4]



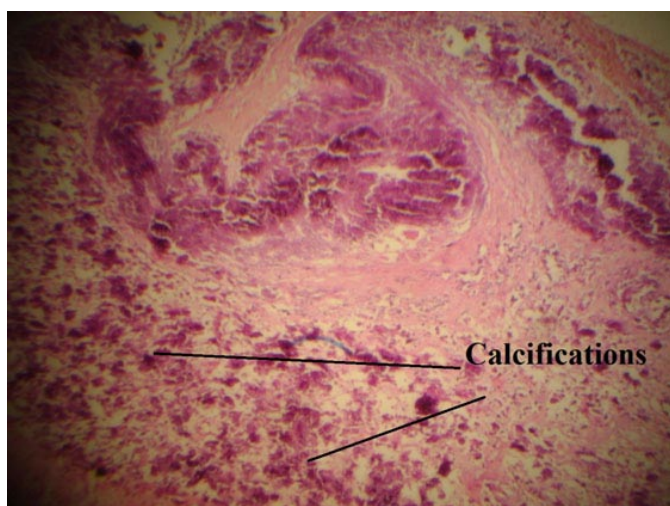

[Table/Fig 4]: Histology of the excised specimen showing multiple areas of calcifications and necrosis within the muscular coat and on serosal surface

DISCUSSION

Intra-uterine intestinal perforation leads to a sterile chemical peritonitis and results from antenatal passage of meconium from the foetal gut into the peritoneal cavity [1], [2], [3].

The usual site of perforation is the small bowel, the distal ileum being the most frequent site [1], [5].

When perforation seals off before birth “fibroadhesive meconium peritonitis” is the rule. When it occurs in utero but remains open “cystic meconium peritonitis” with the open perforation communicating with the cyst cavity is to be expected. Cystic meconium peritonitis is a large meconium filled cyst lined by a thick membrane containing multiple calcium deposits and plaques. When the perforation occurs during labour or in early extra uterine life generalized meconium peritonitis occurs [6].

Intra-uterine bowel perforation leading to meconium peritonitis may be diagnosed prenatally by the presence of generalised foetal ascites, giant pseudocyst, calcifications, dilated bowel loops [1], [2], [3].

According to ultrasonographic findings inutero, patients are classified into three types; type I - massive meconium ascites, type II - giant pseudocyst and type III - calcification and / or small pseudocyst [5].

Foetal CT scan and MRI may confirm the findings of USG [3], [7].

Prenatal assessment is useful for planning delivery and neonatal management. Postnatally plain radiographs, USG and CT scan of abdomen and pelvis may provide sufficient anatomical information depending upon the amount of collection of meconium, and the cause of the antenatal perforation.

Surgical treatment depends upon the clinical presentation and the underlying cause. In cases of antenatal bowel perforation with fibroadhesive meconium peritonitis or cystic meconium peritonitis with ileal atresia the treatment is laparotomy, excision of cyst and primary anastomosis of the intestine would be the best, if possible. [1], [8].

Traditional surgical treatment for multiple atresias has included tapering enteroplasty, resection, and primary anastomosis. They often necessitate en-bloc resection and a single anastomosis, rather than multiple anastomoses.

It is important, however to maintain maximum bowel length to avoid short bowel syndrome. The other surgical options for the multiple atresias are (a) primary end-to-end anastomosis with proximal jejunostomy or ileostomy which carries a high risk of cutaneous problems and electrolyte disturbance from the leaking bile and (b) “shish-kebab technique” - to perforate multiple membranous obstructions as an alternative to multiple resections and intraluminal silastic stents used to support multiple hand-sewn anastomoses [9].

In the present case, as the general condition of the patient was not good with late presentation and fortunately the length of the jejunum and ileum was adequate and the atresia involved to the distal ileum, ileostomy was performed. Mortality is also reported in 10% to 50% of the cases with inutero bowel perforation needing post natal surgical intervention [1], [2].

REFERENCES:

- [1] Abubakar AM, Odelola MA, Bode CO, Sowande AO, Bello MA, Chinda JY, et al. Meconium peritonitis in Nigerian children. *Ann Afr Med* 2008; 7:187-91.
- [2] Wang CN, Chang SD, Chao AS, Wang TH, Tseng LH, Chang YL. Meconium peritonitis in utero - the value of prenatal diagnosis in determining neonatal outcome. *Taiwan J Obstet Gynecol* 2008; 47:391-6.
- [3] Degnan AJ, Bulas DI, Sze RW. Ileal atresia with meconium peritonitis: Fetal MRI evaluation. *Radiology Case* 2010; 4:15-8.
- [4] Lina CH, Wub SF, Linc WC, Chen AC. Meckel's diverticulum induced intrauterine intussusception associated with ileal atresia complicated by meconium peritonitis. *J Formos Med Assoc* 2007; 106: 495-8.
- [5] Kamata S, Nose K, Ishikawa S, Usui N, Sawai T, Kitayama Y, et al. Meconium peritonitis in utero. *Pediatr Surg Int* 2000; 16:377-9.
- [6] Kolawole TM, Bankole MA. Meconium peritonitis presenting as giant cysts in neonates. *British J Radiol* 1973; 46: 964 -7.
- [7] Chan KL, Tang MH, Tse HY, Tang RY, Tam PK. Meconium peritonitis: prenatal diagnosis, postnatal management and outcome. *Prenat Diagn* 2005; 25:676-82.
- [8] Lee YC, Chen CJ. Meconium pseudocyst: a classical and successfully treated case. *J Formos Med Assoc* 2009; 108:247-52.
- [9] Hyseni N, Statovci S, Llullaku S, Rashiti I, Berisha M, Qeku G, et al. Successful treatment of multiple jejuno-ileal atresia by four primary anastomosis and trans anastomotic silastic stents. *J K Science* 2009; 11:136-8.

AUTHORS:

1. Dr. RAJENDRA K GHRITLAHAREY
2. Dr. JYOTI SRIVASTAVA

NAME OF DEPARTMENT(S) / INSTITUTION(S) TO WHICH THE WORK IS ATTRIBUTED:

Dept of Pediatric Surgery, Gandhi Medical College & Associated, Kamla Nehru & Hamidia Hospitals Bhopal, Madhya Pradesh 462 001 (INDIA)

NAME, ADDRESS, TELEPHONE, E-MAIL ID OF THE CORRESPONDING AUTHOR:

Dr Rajendra K Ghritlaharey, Associate Professor, Dept of Pediatric Surgery, Gandhi Medical College & Associated Kamla Nehru & Hamidia Hospitals, Bhopal, Madhya Pradesh 462 001 (INDIA),
E-mail: drrajendrak1@rediffmail.com
Phone: + 91-755 - 4050571(R), 4050261(O)

DECLARATION ON COMPETING INTERESTS: No competing Interests

Date of Submission: **Dec 17, 2010**
Peer Review Completion: **Jan 06, 2011**
Date of Acceptance: **Jan 06, 2011**
Date of Final Publication: **Apr 11, 2011**