

# Correlation of Presence of Candida and Epithelial Dysplasia in Oral Mucosal Lesions

SIDDHARTH KUMAR SINGH<sup>1</sup>, ANJALI GUPTA<sup>2</sup>, S.Y.RAJAN<sup>3</sup>, B.N.PADMAVATHI<sup>4</sup>, G.P.MAMATHA<sup>5</sup>, HEMANT MATHUR<sup>6</sup>, S. BHUVANESHWARI<sup>7</sup>, S.SOUNDARYA<sup>8</sup>

## **ABSTRACT**

**Background**: Candida and epithelial dysplasia have long been associated with oro-mucosal lesions.

**Aim and Objective:** The present study was designed to evaluate the correlation between presence of *Candida* organisms and epithelial dysplasia in various oral mucosal lesions associated with areca nut and tobacco use.

**Materials and Methods:** A total of 50 individuals were selected, between age range of 19-70 y. Three separate cytosmears were prepared for each participant. All the slides were stained with PAS stain and the best slide was viewed for candidal organisms.

**Statistical Tests**: The data was analysed using the SPSS version16. Chi square test was performed.

**Results**: Out of these, samples of 26 participants displayed presence of *Candida*. It was further observed that all the samples that were positive for presence of *Candida* displayed the organism in hyphal form. Out of 50 biopsy specimens stained for presence of *Candida* using PAS stain, samples of only 2 participants demonstrated presence of *Candida* in hyphal form, whereas the biopsy specimens stained for demonstrating dysplastic changes using H&E stain displayed various levels of cellular atypia in samples of 16 participants. Out of these 12 were mild, 3 were moderate & 1 displayed severe dysplastic changes.

**Conclusion**: The study revealed a statistically non significant correlation between the presence of *Candida* and epithelial dysplasia in oral mucosal lesions.

Keywords: Candida, Epithelial dysplasia, Leukoplakia, Lichen planus, Oral submucous fibrosis

# **INTRODUCTION**

Oral cancer is one of the most common forms of malignancy, representing 2–4% of all the malignancies in developed countries and almost 40% of all cancers in the Indian subcontinent. In spite of major advances in diagnostic & therapeutic sciences, the pathology is still one of the major causes of untimely death [1]. The prognosis of patients who are treated early is much better, with five year survival rates as high as 80% [2].

A significant proportion of oral squamous cell carcinomas (OSCC), the most common form of oral malignancy, develop from premalignant lesions such as leukoplakia, erythroplakia as well as conditions like oral submucous fibrosis. Although recent advancement in research methodologies as well as longitudinal follow up of the rate of incidence, confirms genetic factors as a major contributing factor in etiopathogenesis of such malignancies [3-5].

Variety of primarily non-candidal oral mucosal lesions are reported to be associated with candida including leukoplakia, lichen planus, oral submucous fibrosis, fibroma, papilloma, pemphigus vulgaris and cheilitisactinica [6]. In addition, it has recently been observed that Candida albicans is much more frequently detected in the biofilms of oral squamous cell carcinoma sites as well as some premalignant lesions, than in control areas [7]. However, the mechanism of occurrence, as well as the significance of infection in each of these diseases is not established. Absence of confirmatory data regarding such correlation was considered as the need for the current study.

This cross-sectional study was designed to evaluate the presence of candidal organisms with the degree of dysplastic changes in lesions of oral mucosa, with following aims and objectives:

## **AIMS AND OBJECTIVES**

The aims of the study were to investigate the presence of Candidal organisms in oral mucosal lesions, by studying PAS stained cytosmear and histopathological sections of mucosal lesions. The

second aim of the study was investigate the degree of dysplasia of such oral mucosal lesions.

The objective of the study was to correlate the presence of Candidal organisms if any, with the degree of dysplasia of oral mucosal lesions.

# **MATERIALS AND METHODS**

The study involved thorough evaluation of interested volunteers for oral mucosal lesions and investigating for the presence of candidal organisms in Periodic Acid Schiff (PAS) stained cytosmear and histopathologic sections of intra oral lesions. The dysplastic changes of same lesions were investigated by evaluating Hematoxylin& Eosin (H&E) stained histopathologic sections.

Ethical clearance was obtained from the ethical committee of the institution to conduct the study.

During the study period, which spanned for nine months, 65 patients were short listed. Out of these 15 patients had to be excluded from the study either because of their unwillingness to participate in the study or due to some serious systemic problems making them unfit to undergo the surgical procedures. Participants who demonstrated high scores for oral hygiene were not included, as this condition is known to influence number of candidal organisms in the oral micro flora. Hence, the final sample comprised of 50 participants visiting the outpatient section of the Department of Oral medicine. The volunteers not less than 18yrs of age and with clinically definable oral mucosal lesions were included in this study. Patients suffering from any systemic or oral ill health, rendering the person unfit for the surgical procedure, and oral mucosal lesions other than red and white were excluded from this study.

After obtaining the duly signed consent, the participants were examined thoroughly for oral mucosal lesions. The lesions were diagnosed based only on clinical features as explained by Mats Jontell & Palle Holmstrup [8], R.Rajendran [9], Neville, Damm, Allen,

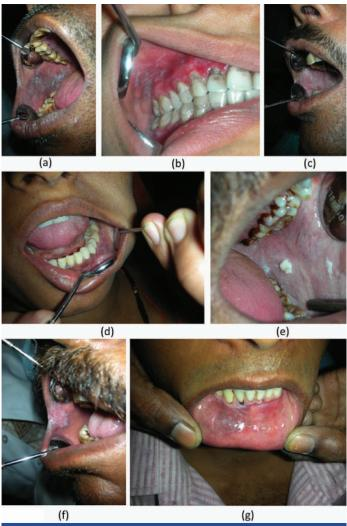

[Table/Fig-1a-g]: Clinical picture of various oral lesions

Bouquot [10]. The details such obtained were sincerely recorded on a custom made performa, designed for the study. The lesions were further photographed for the record purpose.

Exfoliative cytology and Incisional biopsy of the lesion was carried out on the same day of diagnosis of the lesion using standard procedure. The cytosmear and the biopsy specimen were sent to Department of Oral Pathology for evaluation. The incisional biopsy specimen was evaluated using H&E stain and PAS stain to assess the degree of dysplasia and presence of Candidal hyphae respectively. The cytosmear was stained with PAS also to assess candidal hyphae. Cytosmears and histopathological sections were evaluated for hyphal form alone as only this stage of organism describes colonization within epithelium.

H&E stained slides were evaluated for various forms of epithelial dysplastic changes as described by Krammer, et al. 1978[11]. The dysplastic changes were further categorized into: mild, moderate & severe stage. These observations were noted by an oral pathologist. The findings of microscopic pictures were recorded using Microsoft excel software program. The significant fields of histopathological sections were recorded with the help of photomicrograph using Lawrence & Mayo research microscope with camera. The results thus obtained were statistically analysed using Chi square analysis. p-value<0.05 was considered statistically significant.

## **RESULTS**

A total of 50 patients were checked for oromucosal lesions. Out of these 50 patients, 45 patients had lesions on the buccal mucosa, 4 patients had lesions the labial mucosa & one patient had lesions on the gingiva. Out of 45,12 of these patients were smokers, 14 were gutkha chewers, 3 used to keep tobacco quid in their vestibular

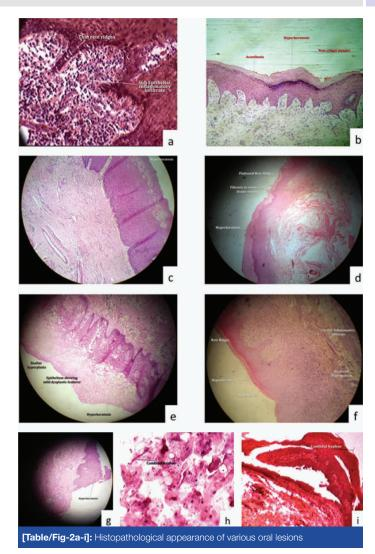

region, 6 patients consumed tobacco and gutkha, 5 patients chewed gutkha and were smokers, 1 patient used tobacco as quid & was smoker, 1 patient chewed pan with tobacco, 1 patient chewed mawa, 2 patients chewed mawa and were smokers. Five patients kept tobacco as quid, chewed gutkha and were smokers.

The clinical as well as histopathological findings of different oral lesions have been shown [Table/Fig-1,2]. [Table/Fig-1a-g] corresponds to clinical pictures of patients suffering from Homogenous leukoplakia, Lichen planus, Oral submucous fibrosis, Lichenoid reaction, Verrucous leukoplakia, Speckled leukoplakia, and Tobacco Pouch Keratosis respectively.

[Table/Fig-2a-i] correspond to the histopathological pictures of Lichenoid reaction, Verrucous Leukoplakia, Homogenous Leukoplakia, OSMF, Speckled Leukoplakia, Lichen planus, Tobacco pouch keratosis, Candidal presence in the histopathological specimen & Candidal presence in the cytosmear respectively.

Majority of the patients (N=15) had Oral Submucous fibrosis, followed by Homogenous leukoplakia (N=13). Amongst the patients who had OSMF, 10 patients demonstrated *candida* in the cytosmear. Histopathological analysis showed that candida was present only in patients who had OSMF and Lichenoid reactions [Table/Fig-3].

No significant differences (p-value= 0.308) were observed between presence of candida in cyto smear with presence of epithelial dysplasia [Table/Fig-4].

No significant differences (p-value= 0.166) were observed between presence of *candida* in cytosmear and *candida* in histopathological specimen [Table/Fig-5].

Frequency distribution of candidal presence among various lesions showed that patients who had OSMF, demonstrated maximum percentage (20%) of candida in cytosmear followed by homogenous

Conditions	Number of Participants	Number of Candida Present in Cytosmear	Number & Type of Dysplasia Present	Number Of Candida Present in Histopathological Specimen	
Oral submucous fibrosis	15	10	4 (Mild-2, Moderate-1, Severe-1)	1	
Homogenous leukoplakia	13	6	4(Mild-3, Moderate-1)	Absent	
Lichen planus	6	5	1 (Moderate)	Absent	
Lichenoid reaction	7	3	1 (Mild)	1	
Speckled leukoplakia	4	1	4 (Mild)	Absent	
Verrucous leukoplakia	2	1	1 (Mild)	Absent	
Tobacco pouch keratosis	3	0	1 (Mild)	Absent	
Total	50	26	16	2	

[Table/Fig-3]:	Lesions	evaluated,	presence	of	candida		cytosmear	and	
histopathological specimen and presence of dysplasia									

Dysplasia		Candida	in Cytosmear	Total
		Present	Absent	
Present	Count	10	6	16
	% of Total	20.0%	12.0%	32.0%
Absent	Count	16	18	34
	% of Total	32.0%	36.0%	68.0%
Total	otal Count		24	50
	% of Total	52.0%	48.0%	100.0%

[Table/Fig-4]: Cross tabulation between presence of Candida in cytosmearand epithelial dysplasia.,  $X^2 = 1.039$ , p=0.308

Candida in histopathological		Candida	in Cytosmear	Total	
specimen		Present	Absent		
Present	Count	2	0	2	
	% of Total	4.0%	0%	4.0%	
Absent	Count	24	24	48	
	% of Total	48.0%	48.0%	96.0%	
Total	Count	26	24	50	
	% of Total	52.0%	48.0%	100.0%	

[Table/Fig-5]: Cross tabulation between presence of Candida in histopathological specimen and Candida in cytosmear,  $X^2 = 1.923$ , p=0.166

leukoplakia (12%). However no significant differences were observed between the presence of candida in cytosmear and different oral lesions. (p-value=0.205) [Table/Fig-6].

No significant differences (p-value= 0.099) were observed between the presence of epithelial dysplasia and various oral lesions [Table/ Fig-7].

# DISCUSSION

Oral yeast carriage denotes colonization of the mouth by yeast without overt infection. The yeast that colonizes in the mouth is the source of oral candidiasis. Candida species are innocuous oral commensals and when optimal conditions supervene, they cause diseases. A diverse array of local factors such as trauma, maceration, atrophy, hyperplasia, dysplasia and systemic factors, such as iron deficiency and malnutrition, may facilitate candidal infection [12].

Presence of Candida in the mouth together with epithelial changes may predispose to candidal infection. Candidal infection together with other co-factors may also induce epithelial atypia and dysplasia leading to malignant change [12].

ese		Total	Candida in Cytosmear			
			Present	Absent		
Oral submucous	Count	15	10	5		
fibrosis	% of Total	30.0%	20.0%	10.0%		
Speckled leukoplakia	Count	4	1	3		
	% of Total	8.0%	2.0%	6.0%		
Verrucous	Count	2	1	1		
leukoplakia	% of Total	4.0%	2.0%	2.0%		
Homogenous	Count	13	6	7		
leukoplakia	% of Total	26.0%	12.0%	14.0%		
Lichen planus	Count	6	5	1		
	% of Total	12.0%	10.0%	2.0%		
Lichenoid reaction	Count	7	3	4		
	% of Total	14.0%	6.0%	8.0%		
Tobacco pouch	Count	3	0	3		
keratosis	% of Total	6.0%	.0%	6.0%		
Total	Count	50	26	24		
	% of Total	100.0%	52.0%	48.0%		

[Table/Fig-6]: Frequency distribution of candidal presence among various lesions.,

The present study was designed to evaluate the correlation between presence of candidal organisms and epithelial dysplasia in various oral mucosal lesions associated with areca nut and tobacco use.

Out of 50 participants included in the study, 15 (30%) were clinically diagnosed with Oral submucous fibrosis, 13 (26%) with Homogenous leukoplakia, 7 (14%) with Lichenoid reaction, 6 (12%) with Lichen planus, 4 (8%) with Speckled leukoplakia, 3 (6%) with Tobacco pouch keratoses and 2 (4%) with Verrucous leukoplakia. Such a spectrum of multiple lesions was also considered in the previous studies done by AW Barrett et al.,[13] & Nada Vuckovic et al., [6].

In the present study, the most common study site was buccal mucosa (45/50, 90%), as the lesions defined in the study were mostly found in relation to buccal mucosa. Several studies report incidence of Candidiasis being more commonly associated with respect to this region [14,15]. Apart from buccal mucosa, lesions were also present on labial mucosa, gingiva, floor of the mouth and oropharynx.

Correlation of presence of Candida with gender was not done as it has already been proved that gender has no influence on the yeast carriage in the mouth [16].

To study the presence of Candida in the superficial layers of the epithelium cytosmears were evaluated, whereas, for evaluating the presence of the fungal organism in deeper layers of the epithelium, histopathological specimen was prepared. Staining for the organism was done with PAS stain both for cytosmears as well as for histopathological specimen. Evaluation of presence of dysplasia was done by staining the histopathological specimen by H&E stain. Similar method has been explained by Nada Vuckovic et al., [6].

In the present study, Candida was diagnosed in 26 out of 50 cytosmears (52%). Lesion having maximum candidal presence detected by exfoliative cytology was Lichen planus accounting for 83.3% (5 out of 6 smears). 25-90% of healthy population are Candida carriers according to certain studies [17-21]. It may also be possible that the increased colonization and prevalence of oral yeast in these lesions is entirely coincidental and merely reflects a changed local environment that allows for the proliferation of these common oral commensals [22, 23]. Thus, the presence of Candida itself may not be sensitive enough to draw any definite conclusion regarding malignant potential. In a similar study, candidal presence was found in 3 out of 30 cases (10%) using exfoliative cytology with PAS staining [6].

Dysplasia		Lesions						Total	
		Oral submucous fibrosis	Speckled leukoplakia	Verrucous leukoplakia	Homogenous leukoplakia	Lichen planus	Lichenoid reaction	Tobacco pouch keratosis	
Present	Count	4	4	1	4	1	1	1	16
	% of Total	8.0%	8.0%	2.0%	8.0%	2.0%	2.0%	2.0%	32.0%
Absent	Count	11	0	1	9	5	6	2	34
	% of Total	22.0%	.0%	2.0%	18.0%	10.0%	12.0%	4.0%	68.0%
Total	Count	15	4	2	13	6	7	3	50
	% of Total	30.0%	8.0%	4.0%	26.0%	12.0%	14.0%	6.0%	100.0%

Other studies using non invasive techniques to estimate the presence of candidal hyphae in the oral cavity, other than exfoliative cytology included: Swab and culture method which yielded 90.1% [24] & 64% [25] yeasts & Rinse and culture method, which yielded 74.7% [7] & 75%[16] yeasts.

[Table/Fig-7]: Cross tabulation between dysplasia and various lesions.,  $X^2 = 10.663$ , p=0.099

The method used to obtain the sample and to detect the fungi significantly affects the findings [17]. There is abundant evidence that values of fungal infection as assessed by PAS staining are lower than those obtained by culture. The disharmony in the study results may be explained by the fact that, majority of previous studies were done by using the culture method to evaluate the presence of candidal organisms as compared to exfoliative cytology in the present study.

In the present study, incidence of dysplasia was maximum in Speckled leukoplakia, accounting for 100% (4 out of 4 participants, Mild dysplasia), followed by Verrucous leukoplakia 50% (1 out of 2 participants, Mild dysplasia).

Candida was present only in 2 out of 50 cases (4%) in histopathological sections. These were present in 1 case of Oral submucous fibrosis with mild dysplasia and Lichenoid reaction with no dysplasia respectively. However, previous studies done based on similar criteria reported the incidence of 20% [6] & 4.7% [13] candida presences in the histological specimens stained by PAS.

Such variations may be because of the site that is studied. It has been previously reported that the tongue, particularly the dorsal surface is the site most vulnerable to candidal infection [17]. It might be because of the physical protection afforded to the candidal organisms by the papillary epithelium. One study done on the similar criteria by AW Barrett [13] revealed that a total of 6.7% tongue biopsies showed fungal infection.

Since in the present study, no specimen for biopsy or cytological evaluation was taken from the tongue mucosa as done by AW Barrett [13], we may have got a lesser proportion of *Candida* positive samples, leading to discrepancy in the results between these two studies.

In the present study, when grades of dysplasia were compared with candidal presence in the histopathological sections, *Candida* was found in mildly dysplastic Oral submucous fibrosis but not found in one case of severely dysplastic Oral submucous fibrosis. *Candida* was also found in Lichenoid reaction which showed no dysplastic features. Thus in our study, we could not correlate candidal presence to degree of dysplasia. This could probably be because of reduced number of sample size.

When different oral lesions were evaluated, a discrepancy of candidal organisms and epithelial dysplasia was observed, in most of the lesions.

Summarizing the results of the present study, *Candida* was present in 32% of cases without dysplasia, and 20 % with dysplasia, and no correlation was observed between presence of *candida* & epithelial dysplasia among various oral lesions (p-value 0.308). The retrospective study done by Luis Carlos Spolidorio et al.,[26]. also showed a similar result. On the contrary, AW Barrett et al., [13] found a statistically significant association between histologically

determined fungal infection and epithelial dysplasia. These variations in the present study and other studies could be because of small sample size, variation in collection of sample and processing techniques.

After obtaining the biopsy specimen & exfoliative cytology specimen, various patients were treated in accordance with their lesions. All the patients were advised to guit the habit of tobacco consumption and areca nut chewing. Patients having Grade I & II OSMF were given intra lesional injections of dexamethasone sodium phosphate (4mg/ml) and hyaluronidase (1500 IU). The intra-lesional injections were given at multiple sites once a week for six weeks. Grade III OSMF patients were referred to oral surgeon for surgical excision of fibrous bands. Patients having leukoplakia were treated using 13-cis retinoic acid, 2 mg/kg body weight for three months, with periodic follow up. Regime used for Lichen planus patients consisted of topical application of 0.1% triamcinolone acetonide (Ointment TESS) four times a day for two weeks. As per for Lichenoid reaction patients, the causative agent was evaluated and removed. In case of persistent erythema & burning sensation, ointment TESS was advised for a period of 2 weeks.

All the patients having moderate & severe dysplasia were referred to an oncologist for further opinion & treatment.

## CONCLUSION

The overall analysis of the study revealed no positive correlation between the incidence as well as severity of epithelial dysplasia, with the presence of candidal organisms. Though the cytosmears demonstrated the organisms to a greater extent, this may not be considered as reliable evidence, significant enough to adapt such protocol during investigation of premalignant lesions. Neither it can be considered to have a prognostic value as cytosmears could always be expected to get contaminated with *Candida*, that are otherwise present as normal commensal. The result of cytosmear did not correlate with the histopathological sections stained for *Candida*, which further weakens the hypothesis of association of *Candida* with the degree of epithelial dysplasia. But at the same time, it is also realized that a longitudinal study involving greater number of lesions utilizing newer sophisticated techniques to access candidal presence may provide better answers.

# REFERENCES

- [1] Mehrotra R, Singh M, Kumar D, Pandey AN, Gupta RK, SinhaUS. Age specific incidence rate and pathological spectrum or oral cancer in Allahabad. *Indian J Med Sci.* 2003; 57(9): 400-04.
- [2] Mehrotra R, Gupta A, Singh M, Ibrahim R. Application of cytology and molecular biology in diagnosing premalignant or malignant oral lesions. Mol Cancer. 2006;5:11.
- [3] Das BR, Nagpal JK. Understanding the biology of oral cancer. Med Sci Monit. 2002;8(11):RA258-67.
- [4] Epstein JB, Silverman SJ, Sciubba J, Epstein JD. Defining the risk of oral premalignant lesions. *Oral Oncology.* 2009; 45: 297–98.
- [5] Nagpal JK, Patnaik S, Das BR.Prevalence of high-risk human papilloma virus types and its association with P53 codon 72polymorphism in tobacco addicted oral squamous cell carcinoma (OSCC) patients of Eastern India. *Int J Cancer*. 2002;10:97(5):649-53.
- [6] Vuckovic N, Bokorbratic M, Vuckovic D, Picuric I. Presence of Candida albicans in potentially malignant oral mucosal lesions. Arch Onco. 2004; 12(1): 51-54.

- [7] McCullough M, Jaber M, Barrett AW, Bain L, Speight PM, Porter SR. Oral yeast carriage correlates with presence of oral epithelial Dysplasia. *Oral Oncol.* 2002; 38(4):391-93.
- [8] Jontell M &Holmstrup P. Red and White lesions of the oral mucosa, Burket's Oral Medicine, Eleventh edition: BC Decker Inc., 2008.
- [9] R. Rajendran, Benign and Malignant Tumors of the Oral Cavity, Shafer's textbook of oral pathology, 5th edition: Elsevier, 2007.
- [10] Neville, Damm, Allen, Bouquot, Epithelial Pathology, Oral & maxillofacial pathology, Second edition: Saunders, 2005.
- [11] Kramer IR, El-Labban N, Lee KW. The clinical features and risk of malignant transformation in sublingual keratosis. Br Dent J. 1978; 144(6): 171-80.
- [12] Samaranayake LP, MacFarlane TW. Oral candidosis. London: Wright, 1990.
- [13] Barrett AW, Kingsmill VJ, Speight PM. The frequency of fungal infection in biopsies of oral mucosal lesions. *Oral Dis.* 1998 Mar;4(1):26-31.
- [14] Ghezzi MC, Trancassini M, Cipriani P, Mancini C, Brenciaglia MI.. Comparison between adherence of C. albicans and Candida spp. to human epithelial cells. *Boll Ist Sieroter Milan*. 1986;65(5):436-39.
- [15] Ghannoum M, Abu Elteen K. Correlative relationship between proteinase production, adherence and pathogenicity of various strains of *Candida albicans*. *J Med Vet Mycol.* 1986 Oct;24(5):407-13.
- [16] Ariyawardana A, Panagoda GJ, Fernando HN, Ellepola AN, Tilakaratne WM, Samaranayake LP. Oral submucous fibrosis and oral yeast carriage – a case control study in Sri Lankan patients. Mycoses. 2007;50(2):116-20.

- [17] Arendorf TM, Walker DM. The prevalence and intra-oral distribution of Candida albicans in man. *Arch Oral Biol.* 1980;25(1):1-10.
- [18] Simons RDGP. Moniliasis domestic aoris ;The Presence of Candida albicans on normal oral mucosa. Excerpta Med. 1962; 16:3-4.
- [19] Lehner T. Oral candidosis. Dent Pract Dent Rec. 1967;17(6):209-16.
- [20] Odds FC.Candida infections: an overview. Crit Rev Microbiol. 1987;15(1):1-5.
- [21] Fotos PG, Hellstein JW. Candida and candidosis, Epidemiology, diagnosis and therapeutic management. Dent Clin North Am. 1992;36(4):857-78.
- [22] Samaranayake LP, Mac Farlane TW, Lamey PJ, Ferguson MM. A comparison of oral rinse and imprint sampling techniques for the detection of yeast, coliform and Staphylococcus aureus carriage in the oral cavity. J Oral Pathol. 1986;15:386– 88.
- [23] Sweet SP, Denbury AN, Challacombe SJ. Salivary calprotectin levels are raised in patients with oral candidiasis or Sjogren's syndrome but decreased by HIV infection. Oral MicrobiolImmunol. 2001;16(2):119-23.
- [24] Reichart PA, Khongkhunthian P, Samaranayake LP, Yau J, Patanaporn V, Scheifele C. Oral Candida species and betel quid-associated oral lesions in Padaung women of Northern Thailand. Mycoses. 2005 Mar;48(2):132-36.
- [25] Krogh P, Holmstrup P, Thorn JJ, Vedtofte P, Pindborg JJ. Yeast species and biotypes associated with oral leukoplakia and lichen planus. Oral Surg Oral Med Oral Pathol. 1987;63(1):48-54.
- [26] Spolidorio LC, Martins VR, Nogueira RD, Spolidorio DM. The frequency of Candida sp. in biopsies of oral mucosal lesions. *PesquiOdontol Bras.* 2003;17(1):89-93.

#### PARTICULARS OF CONTRIBUTORS:

- 1. Senior Lecturer, Department of Oral Medicine & Radiology, Sri Aurobindo College of Dentistry, Indore, Madhya Pradesh, India.
- 2. Senior Lecturer, Department of Oral Medicine & Radiology, Sri Aurobindo College of Dentistry, Indore, Madhya Pradesh, India.
- 3. Professor & Head, Department of Oral Medicine & Radiology, Darshan Dental College & Hospital, Loyara, Udaipur, Rajasthan, India.
- 4. Professor, Department of Oral Medicine & Radiology, Darshan Dental College & Hospital, Loyara, Udaipur, Rajasthan, India.
- 5. Professor, Department of Oral Medicine & Radiology, CODS, Davangere, Karnataka, India.
- 6. Senior Lecturer, Department of Oral Medicine & Radiology, Pacific Dental College, Udaipur, Rajasthan, India.
- 7. Reader, Department of Oral Medicine & Radiology, Pacific Dental College, Udaipur, Rajasthan, India.
- 8. Senior Lecturer, Department of Oral & Maxillofacial Pathology, Best Dental College, Madurai, India.

#### NAME, ADDRESS, E-MAIL ID OF THE CORRESPONDING AUTHOR:

Dr. Siddharth Kumar Singh,

Senior Lecturer, Department of Oral Medicine & Radiology, Sri Aurobindo College of Dentistry, Indore, Madhya Pradesh, India.

Phone: 0992999576, E-mail: canine0909@gmail.com

FINANCIAL OR OTHER COMPETING INTERESTS: None.

Date of Submission: May 05, 2014
Date of Peer Review: Jul 17, 2014
Date of Acceptance: Aug 11, 2014
Date of Publishing: Oct 20, 2014